What is the best diagnosis?

- A. Leukocytoclastic vasculitis
- B. Cryoglobulinemia
- C. Churg-Strauss syndrome
- D. Urticaria
- E. Dermatitis herpetiformis

Urticaria

Pearls



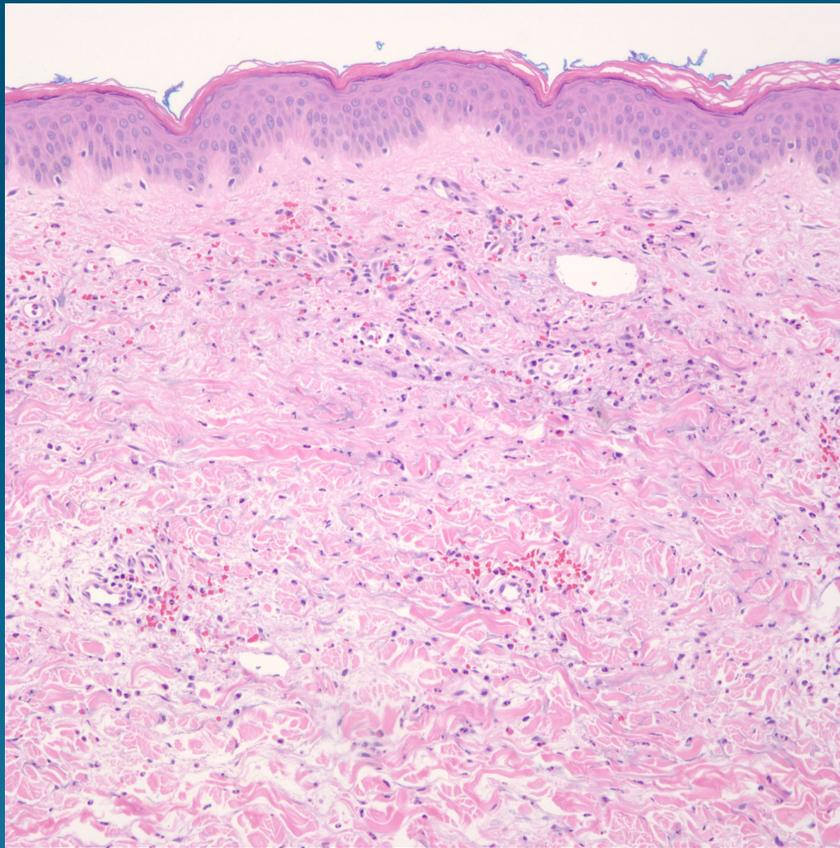

- Superficial and deep perivascular mixed cell dermatitis with eosinophils and neutrophils
- Papillary dermal edema
- Should have no interface dermatitis or vasculitis